Location of the Sylvian Fissure



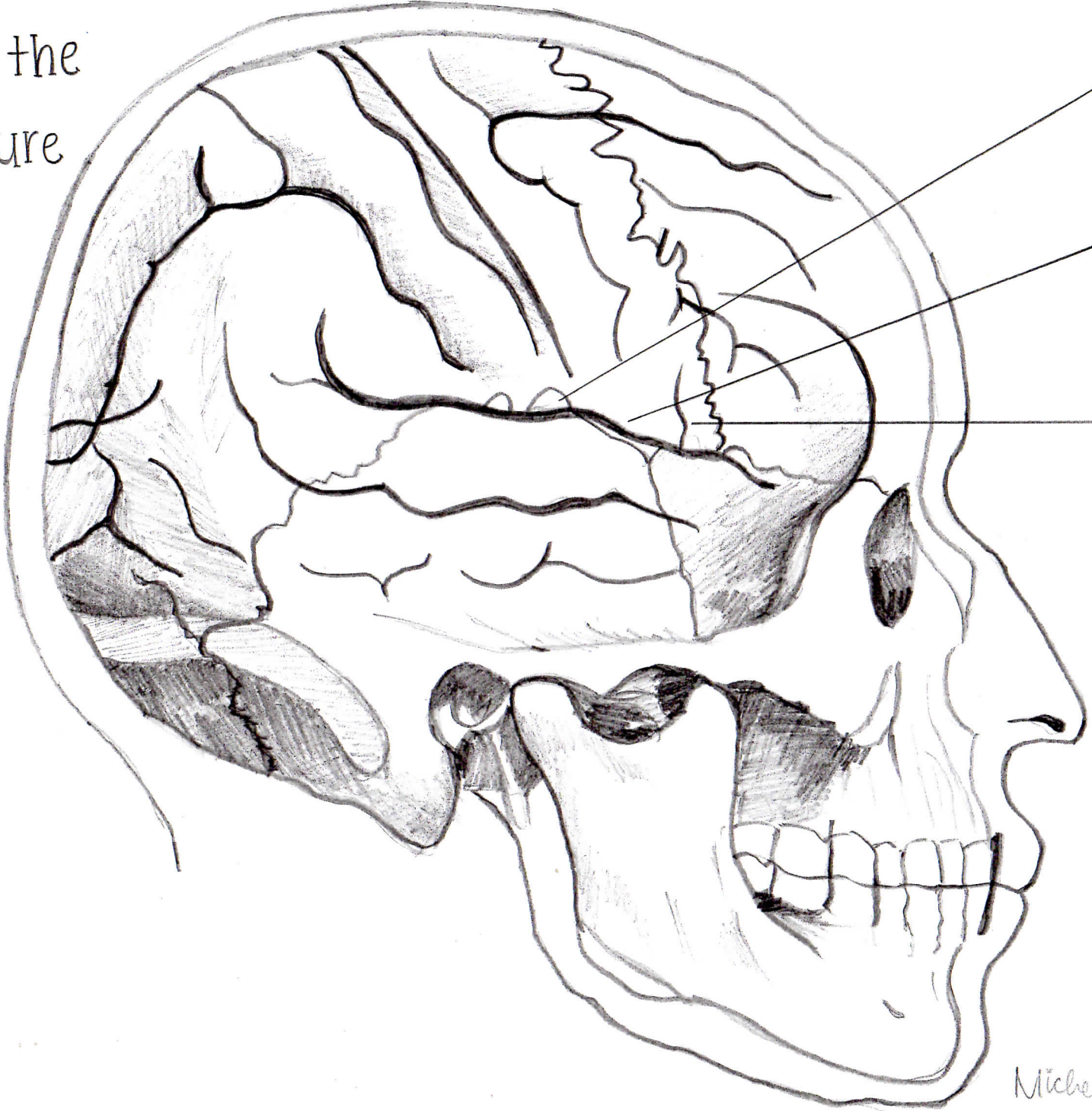

Posterior horizontal limb of Sylvian - Fissure

Main portion of Sylvian Fissure

Ascending limb of Sylvian Fissure